## International Journal of Pharmacy and Pharmaceutical Sciences

ISSN- 0975-1491

Vol 7, Issue 8, 2015

**Original Article** 

## HEPATOPROTECTIVE EFFECT OF VIRGOLIV SYRUP AGAINST CCL<sub>4</sub> INDUCED HEPATIC INJURY IN RATS

## DEEPA K. INGAWALE<sup>a</sup>, PRABOTH V. SHAH<sup>b</sup>, SNEHAL S. PATEL<sup>a\*</sup>

<sup>a</sup>Institute of Pharmacy, <sup>b</sup>Virgo UAP Pharma Pvt. Ltd., Nirma University, Sarkhej-Gandhinagar Highway, Ahmedabad-382481, (Gujarat, India) Email: snehal.patel@nirmauni.ac.in

## Received: 05 Mar 2015 Revised and Accepted: 26 Jun 2015

### ABSTRACT

Objective: To evaluate the hepatoprotective effect of Virgoliv syrup on CCl4 induced hepatic injury in rats.

**Methods:** The hepatic injury was induced by intra peritoneal injection of 0.3 % CCl<sub>4</sub> (10 ml/kg) diluted with olive oil (1:1). The biochemical parameters such as alanine aminotransferase (ALT), aspartate aminotransferase (AST), total bilirubin (TB) and alkaline phosphatase (ALP) and antioxidant enzymes such as malondialdehyde (MDA), reduced glutathione (GSH), catalase (CAT) and superoxide dismutase (SOD) were estimated to assess the liver function. The histopathological changes of liver tissues were studied and compared with silymarin.

**Results:** The levels of biochemical parameters such as ALT, AST, ALP and TB were significantly increased in CCl<sub>4</sub> treated rats when compared with the normal rats but the Virgoliv syrup treated rats showed maximum reduction of ALT, AST, ALP and TB levels in significant manner. The CCl<sub>4</sub> treated rats showed significantly increase in MDA and decrease in GSH, CAT and SOD levels of liver tissue when compared to control rats. Treatments of rats with Virgoliv syrup and silymarin showed significant improvment in antioxidant enzyme levels in liver tissue. The hepatoprotective effect of Virgoliv syrup was confirmed by histopathological examination of liver tissues.

**Conclusion:** It can be concluded that Virgoliv syrup showed significant hepatoprotective activity against CCl<sub>4</sub> induced hepatic damage and this might be due to scavenging of free radicals as evident by recovery of antioxidant enzymes such as CAT, GSH and SOD towards normalization and decreased lipid peroxidation.

Keywords: Virgoliv syrup, Carbon-tetrachloride, Hepatoprotection, Silymarin, Histopathology.

## INTRODUCTION

Virgoliv syrup (VLS) is an herbal liquid formulation useful for hepatoprotective, digestive, anthelmintics and blood purifier activity. The liver is a crucial organ in the human body that plays an essential role in detoxification and metabolism of various endogenous and exogenous injurious substances [1]. It is subjected to the variety of insults due to viral infections, hepatitis, cirrhosis metabolic disorders, diabetes, and alcoholism and drug abuse [2, 3]. The toxic substances in the environment are absorbed from the intestinal tract and gain entry to the liver resulting in a variety of liver illness. The various types of liver disorders are categorized into hepatitis, cirrhosis, tumors, liver cell necrosis, metabolic and degenerative lesions and many more. But most commonly liver disorders can arises due to excessive consumption of drugs, environmental pollution and alcohol intoxication. Thus, hepatic diseases are one of the severe health problems [4]. The synthetic drugs used in the treatment of liver diseases have numerous serious side effects on health [5]. Thus, management of hepatic disorders is a biggest challenge to the modern medicine.

Carbon tetrachloride (CCl<sub>4</sub>) is the most extensively used toxin for the experimental induction of liver injury in laboratory animals [6]. The CCl<sub>4</sub> is metabolized by hepatic cytochrome P-450 enzyme, which results into formation of unstable trichloromethyl (CCl<sub>3</sub>) and trichloromethyl peroxyl (CCl<sub>3</sub>O<sub>2</sub>) radicals [7]. Both trichloromethyl and its peroxy radical binds to proteins or lipids of the cell membrane, or removes a hydrogen atom from an unsaturated lipid, initiating the process of lipid peroxidation that results into hepatic damage [8]. The single dose administration of CCl<sub>4</sub> to laboratory animals produces a centrilobular necrosis and fatty changes in the liver.

The progress of hepatic necrosis is coupled with an outflow of hepatic enzyme into serum [9, 10]. Thus, hepatic necrosis results into biochemical changes of liver those are parallel to the clinical features observed in acute viral hepatitis [11-13]. The hepatic injury induced by CCl<sub>4</sub> toxin is characterized by two phases: First phase, a direct oxidative stress leading to hepatocyte death [14] and second

phase, hepatic damage from tumor necrosis factor alpha (TNF- $\alpha$ ) activated macrophages (Kupffer cells) [15, 16] and proinflammatory cytokines such as IL-1, IL-12 and IL-18 [17].

Herbal drugs play a pivotal role in the management of the variety of liver disorders that speed up the natural healing processes of the liver. Numerous medicinal plants and their formulations are used for the liver disorders in ethanomedical practices as well as traditional system of medicine in India [18]. Natural antioxidants are known for scavenging of free radicals and enhancing the endogenous antioxidant enzyme levels such as superoxide dismutase (SOD), reduced glutathione (GSH), catalase (CAT) and glutathione peroxidase (GPx) [19]. The herbs full of natural antioxidants can act as powerful hepatoprotective agent with antioxidant activity [20]. Plenty of research reports on medicinal plants pointed out that natural chemical constituents exhibited strong antioxidant activity that could protect the liver from  $CCI_4$ -induced damage [21], as they consists of lots of free radical scavenger such as phenolic acids and flavonoids as a key constituent.

The hepatoprotective activity of individual plants listed in VLS formulation has been already reported. VLS is multi herbal formulation used by ayurvedic practitioners for the treatment of liver dysfunction. In the present study, the VLS was examined for hepatoprotective effect in an animal model. Based on diversified pharmacological properties and its use in liver diseases in traditional Indian System of Medicine, an attempt has been made to validate the combinations of these plants for its hepatoprotective potential against most widely used hepatotoxin CCl<sub>4</sub> in experimental studies because drugs with multiple mechanisms of protective action are very limited, therefore the present study will be undertaken to investigate the hepatoprotective model.

The present study was aimed to evaluate the *in vivo* hepatoprotective activity of VLS against CCl<sub>4</sub> induced hepatotoxicity in rats. The study consists of effects of VLS on the biochemical determinations of serum levels of alanine aminotransferase (ALT),

aspartate aminotransferase (AST), alkaline phosphates (ALP) and total bilirubin (TB) and the levels of hepatic antioxidants such as malondialdehyde (MDA), SOD, CAT and GSH in liver homogenate were also studied in combination with histopathological examination of liver tissue. In this study, the results were compared with silymarin (a polyphenolic flavonoid) isolated from milk thistle with clinically proven hepatoprotective effect [22].

## MATERIALS AND METHODS

### **Experimental animals**

Sprague–Dawley rats of either sex, weighing 200-250 g maintained under standard husbandry conditions (temperature 23±2 °C relative humidity 55±10 % and 12 h light: 12 h dark cycle) were used for all experiments. The animals were fed on a pelleted diet (Hindustan animal feeds, Gujarat) and water *ad libitum*. All the experiments

described in the present study were conducted as per protocol number IPS/PCOL/CONS12-13/1008 dated 17-08-2012.

### Drugs and chemicals

The VLS was obtained from Virgo UAP Pharma Pvt. Ltd. Ahmedabad, Gujarat. Carbon tetrachloride (CCl<sub>4</sub>) and Silymarin were purchased from Merck India Ltd., Mumbai. Assay kits for serum aspartate aminotransferase (AST), alanine aminotransferase (ALT), alkaline phosphatase (ALP) and total bilirubin (TB) were purchased from Accurex Biomedical PVT. Ltd., Mumbai. All other chemicals and reagents used in the study were of analytical grade and obtained from Sigma Chemicals.

## **Polyherbal formulation**

The VLS is obtained from Virgo UAP Pharma Pvt. Ltd. Ahmedabad, Gujarat.

## Table 1: Virgoliv syrup polyherbal formulation

Plants used in the formulation	Part used	Indication	Dose
Eclipta alba	Whole Plant	20 mg	
Plumbago zeylanica	Root	20 mg	Children: ½ to 1 teaspoonful three times a
Andrographis paniculata	Whole Plant	20 mg	day
Boerhavia diffusa	Root	20 mg	
Solanum nigrum	Whole Plant	12 mg	Adult: 1 to 2 Teaspoonful three times a day
Tecomella undulate	Stem bark	16 mg	or as advised by the Physician
Picrorhiza kurroa	Rhizome	8 mg	
Cissampelos pareira	Root	12 mg	
Operculina turpethum	Root	12 mg	
Embelia ribes	Fruit	12 mg	
Cichorium intybus	Seed	16 mg	
Phyllanthus niruri	Whole Plant	16 mg	
Tinospora cordifolia	Stem	12 mg	
Tephrosia purpurea	Whole Plant	8 mg	
Piper longum	Fruit	8 mg	
Berberis aristata	Stem	10 mg	
Cassia occidentalis	Seed	12 mg	

## Acute toxicity study

Healthy adult female albino mice (18-22g) were subjected to acute toxicity study as per guidelines (AOT 425) suggested by the organization for economic co-operation and development (OECD-2000). The mice were observed continuously for 2 h for behavioral, neurological and autonomic profiles, after 24 hours and seven days for any sign of toxicity or mortality [23]. According to OECD guidelines 2000 and AOT 425 the acute toxicity studied are only performed in female mice.

### Carbon tetrachloride induced hepatotoxicity

The animals were divided into five groups comprising six mice in each. The group I (normal control) and group II (induced control) were received distilled water (10 ml/kg, p. o.) for 7 days. The animals of group III were treated with VLS (1 ml/kg, p. o.) respectively. The group IV animal was treated with standard drug silymarin (100 mg/kg, p. o.) In this protocol, all animals except group 1 received 0.3 % CCl<sub>4</sub> (10 ml/kg, i. p.) dilution with olive oil 1:1 after 1 h of their respective treatment on the 7th day.

The treatments were continued for 7 days and on the  $8^{th}$  day of the experiment all animals were sacrificed under light ether anesthesia and blood collected without the use of anti-coagulant for serum preparation. The blood samples were collected by direct cardiac puncture and allowed to stand for 10 min before centrifuged at 2,000 rpm for 10 min.

The dose of VLS was selected depending on the body surface area to body weight ratio the adult VLS dose has been converted to rat dose (1 ml/kg, p. o.). The silymarin standard is used in 50, 100, 200 mg/kg concentrations for hepatoprotective activity. So 100 mg/kg dose (the dose in between 50 to 200 mg/kg, p. o.) was selected for the present study.

# Estimation of serum biochemical parameters (ALT, AST, ALP and TB level)

The liver damage was assessed by the estimation of serum activities of ALT, AST, ALP and TB using commercially available test kits (Span diagnostic Limited, India) and the results were expressed in IU/I.

## Estimation of hepatic antioxidant enzymes activities (MDA, GSH, CAT and SOD)

The malondialdehyde (MDA) content, a measure of lipid peroxidation, was estimated by its ability to react with thiobarbituric acid forming a 1:2 adduct [24]. Estimation of GSH content was performed spectrophotometrically, using Ellmans reagent [25]. Catalase activity was kinetically determined by monitoring the rate of decomposition of hydrogen peroxide [26]. SOD activity was measured by the degree of inhibition of the reduction of nitroblue tetrazolium dye [27].

### Histopathological studies of liver tissues

The sample of liver tissue was collected and fixed in 10% formalin, dehydrated in graduated ethanol (50–100%), cleared in xylene, and embedded in paraffin. Sections 4–5  $\mu$ m thick were prepared by microtome and then stained with hematoxylin and eosin (H & E) dye for photomicroscopic observation including cell necrosis, fatty change, hyaline regeneration, ballooning degeneration. Finally, the sample was analyzed by assessing the morphological changes under a light microscope.

### Statistical analysis

The data are expressed as mean±SEM from 6 rats in each group. The difference among means has been analyzed by one-way analysis of variance (ANOVA) followed by *Tukey's* multiple comparison test. The minimum level of significance was fixed at P<0.05.

## RESULTS

## Acute toxicity study

Acute toxicity study shows that VLS was safe up to 2000 mg/kg, body weight. Animals were alive, active and healthy during the observation period.

### **Estimation of biochemical parameters**

The hepatic injury induced by 0.3 % CCl<sub>4</sub> (10 ml/kg, i. p.) resulted in an increase in serum ALT, AST, ALP and TB levels as compared to the normal control group. The treatment of rats with VLS (1 ml/kg, p. o.) significantly reduced serum ALT, AST, ALP and TB levels as

compared to the  $\rm CCl_4$  treated group. This observation was comparable to that of silymarin, a standard hepatoprotective drug.

## Estimation of antioxidant enzymes activities

The treatment of rats with the VLS (1 mg/kg, i. p.) effectively restored the elevated levels of MDA, which was comparable to silymarin (100 mg/kg, i. p.).

The GSH, CAT and SOD concentrations of liver tissue were significantly reduced with the administration of 0.3 % CCl<sub>4</sub> (10 ml/kg, i. p.). A significant increase in GSH, CAT and SOD levels was observed with VLS (1 ml/kg, i. p.) dose and silymarin treatment.

Table 2: Effect of Virgo	oliv svrup on serum marke	r enzymes in CCl <sub>4</sub> induced h	epatotoxicity in rats

Groups	Dose	ALT (IU/I)	AST (IU/I)	ALP (IU/I)	TB (g/dl)
Control	10 ml/kg, p. o	50.33±4.20	58.80±5.41	29.75±2.57	0.37±0.08
CCl <sub>4</sub>	0.3%	108.8±11.78***	97.50±9.80***	55.68±5.50***	1.17±0.13***
VLS+CCl <sub>4</sub>	(10 ml/kg, i. p.) 1 ml/kg, p. o.	68.83±5.78###	67.60±5.38###	33.29±3.20###	0.64±0.16###
Silymarin+CCl <sub>4</sub>	100 mg/kg, p. o.	62.28±6.16###	63.80±5.08###	30.12±2.90###	0.52±0.12###

Values are mean $\pm$ SEM, n = 6, \*\*\* (P<0.001), # (P<0.05), ##(P<0.01), ###(P<0.001), CCl<sub>4</sub> data were analyzed by using one-way ANOVA followed by *Tukey's* multiple comparison test. AST, ALT, ALP and TB (Serum Alanine Transaminase, Serum Aspartate Transaminase, Serum Alkaline phosphatase and Serum Total bilirubin

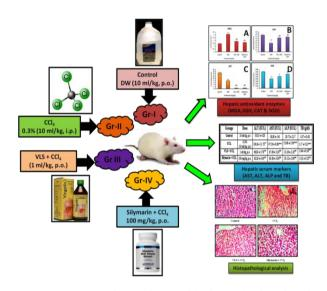

Fig. 1: Experimental procedure and findings of CCl<sup>4</sup> induced hepatotoxicity

### Histopathological studies of liver tissues

The histological observations fundamentally supported the results obtained from serum biomarkers and hepatic antioxidant enzymes. The liver section in control animals had normal hepatic cells with well preserved cytoplasm, prominent nucleus and central vein (fig. 3A), whereas administration of carbon tetrachloride in animals showed severe centrilobular necrosis, inflammatory changes, lymphocyte infiltration, vacuolization and ballooning degeneration indicating severe damage of liver cytoarchitecture (fig. 3B). The administration of VLS (1 ml/kg, i. p.) showed recovery and protection from hepatocyte degradation, centrilobular necrosis, vacuolization (fig. 3C). All the fig. are compared with standard drug silymarin as shown in (fig. 3D).

## DISCUSSION

The present study demonstrates the hepatoprotective effects of VLS against CCl<sub>4</sub> induced liver injury in rats. The vital organs present in vertebrates and some other animals is liver responsible for protein synthesis, and building of biochemical substances crucial for

metabolism and detoxification of toxic chemicals and drugs. Hence, it is considered as one of the target organ for chemically induced liver injuries. CCl<sub>4</sub> is act as a direct hepatotoxic chemical responsible for production of liver centrilobular necrosis and steatosis [28-30]. CCl<sub>4</sub> is metabolized to trichloromethyl radical (•CCl<sub>3</sub>) is mediated by CYP2E1, as well as CYP2B1 and possibly by CYP3A enzyme [31].

The •CCl<sub>3</sub> radical reacts with molecular oxygen to form a highly reactive trichloromethyl peroxy radicals (CCl<sub>3</sub>OO•) that are important mediators of CCl<sub>4</sub> induced liver injury. These trichloromethyl and trichloromethyl peroxy radicals then react with the sulfhydryl groups of glutathione and protein thiols of cell membrane. The covalent binding of these radicals to sulfhydryl-containing proteins in cells initiate the progression of membrane lipid peroxidation and cell necrosis [8]. This process results into the loss of cellular membrane integrity resulting in formation of pores in the cell membranes. A variety of biochemical enzymes such as, AST, ALT, ALP and bilirubin are usually present in the liver cells. In hepatic injuries, the leakage of these enzymes takes place from the senzymes in serum. [32] In the present study VLS a liquid herbal formulation containing many herbal plants rich in antioxidants restored the increased hepatic markers levels towards normal.

Several research studies have confirmed that the hepatic fibrosis can be attenuated if treated at a nearly stage and if not treated it is converted to irreversible cirrhosis and hepatocellular carcinoma [33-34]. Numerous studies have revealed that CCl<sub>4</sub> hepatotoxicity may be prevented by antioxidants supplementation which represents a rational use in the treatment of liver disorders [35-37]. Cellular antioxidant enzymes represent the innate defense system of the human body and these enzymes can be effectively scavenged by free radicals and limit their toxicity to human body [38]. Superoxide dismutase, catalase, reduced glutathione are the major enzymes have free radical scavenging property which involved in the protection of cells from oxidative stress [39]. SOD, CAT and GSH ameliorate the damaging effects of superoxide anion and hydrogen peroxide by converting them into nontoxic compounds [40]. SOD is a metalloenzyme that protects the cell from toxicity by the dismutation of superoxide radical into hydrogen peroxide and oxygen [41]. Hydrogen peroxide is a major product formed in normal cellular functioning which in extreme quantity can cause oxidative stress. Catalase, an enzyme with the prosthetic group as hematin is predominantly present in all aerobic cells in the cytochrome system. It is sufficiently available in the liver and responsible for normal functioning of hepatocytes [42]. It catalyses

the decomposition of hydrogen peroxide to form water and oxygen. Glutathione is a non-enzymatic antioxidant which is involved in the protection of cells from oxidative stress [43]. The reduced form of glutathione donates the electron to reactive species converting them into nonreactive species. The reactive glutathione thus formed get oxidized to form glutathione disulfide. Reduced glutathione has been recycled from glutathione disulfide by the enzyme glutathione reductase. Thus reduced glutathione is directly involved in the scavenging of reactive oxygen radicals formed in the cell due to oxidative stress [44]. All these antioxidant enzymes (SOD, CAT and GSH) are equally involved in the first line of defense mechanism against oxidative stress generated by free radicals. Natural antioxidants protect the cell from free radicals either by scavenging the free radical species or by inhibiting the oxidative reaction by self oxidation. Lipid peroxidation causes major cellular damage due to generation of reactive oxygen species by CCl<sub>4</sub> intoxication. These free radicals react with the phospholipids of the cell membrane, initiating a chain of reactions. This lipid peroxidation generates a number of end products that are injurious to the cell. MDA is a highly reactive end product which is considered as the indicator of lipid peroxidation [24].

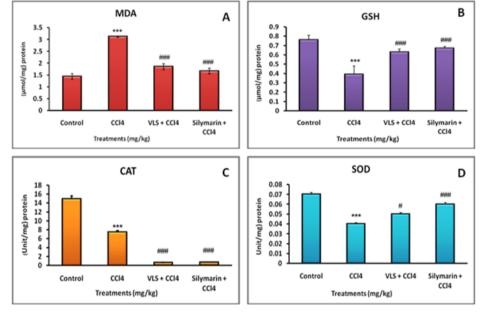

Fig. 2: Effect of VLS on hepatic antioxidant enzyme levels in CCl4 induced hepatotoxicity in rats A) MDA B) GSH C) CAT D) SOD

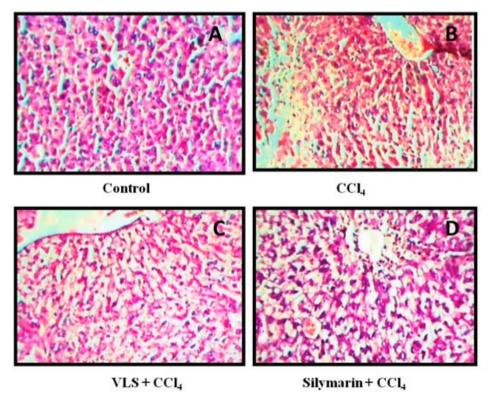

Fig. 3: Histopathological sections of liver with CCl<sub>4</sub> induced hepatotoxicity (A) Control rats (B) CCl<sub>4</sub> treated rats (C) VLS+CCl<sub>4</sub> treated rats (D) Silymarin+CCl<sub>4</sub> treated rats

In our study it has been found that the drastic decrease in the levels of SOD and GSH oxidative enzyme has been reported in CCl<sub>4</sub> treated group. It may be due to inactivation of the antioxidant enzymes by reactive oxygen species [21]. Treatment with VLS (1 ml/kg, i. p.) Significantly (p<0.05, p<0.001) increased the enzymatic activities of SOD and GSH towards normal levels. The hepatic CAT activity was found to be decreased after CCl4 administration. Animal groups administered with VLS (1 ml/kg, i. p.) significantly (p<0.001) increased the level of CAT activity. In this present study it has been found that the level of MDA was significantly higher in the CCl<sub>4</sub> treated group compared to the normal group. The treatment with VLS (1 ml/kg, i. p.) has significantly (P<0.001) decreased the levels of MDA. Many research studies have reported that scavenging of free radical is an important mechanism of hepatoprotective activity by inhibiting the binding of CCl<sub>4</sub> free radicals to the cell membrane and thus protecting the cell from lipid peroxidation and cellular damage [45, 46].

The serum and hepatic biochemical results of hepatoprotective activity of the VLS have been further confirmed by the histopathological analysis of liver tissues. In the CCl<sub>4</sub> model group, the severe hepatic injury including centrilobular necrosis, inflammatory changes, lymphocyte infiltration, vacuolization and ballooning degeneration indicating severe damage of liver cytoarchitecture was observed in the liver histopathological sections. The VLS treated groups showed lesser destruction in the cellular architecture which might be attributed to the rapid regenerative capacity of liver after damage [47]. The results of histopathological analysis were compared to standard hepatoprotective drug silymarin. Silymarin is a known hepatoprotective agent obtained from plant *Silybum marianum* is reported to have a protective effect on hepatocytes plasma membrane and possess multiple mechanisms of actions against different types of hepatotoxic agents.

VLS is a liquid herbal formulation and its major constituents are Eclipta alba, Plumbago zeylanica, Andrographis paniculata, Boerhavia diffusa, Solanum nigrum, Tecomella undulate, Picrorhiza kurroa, Cissampelos pareira, Operculina turpethum, Embelia ribes, Cichorium intybus, Phyllanthus niruri, Tinospora cordifolia, Tephrosia purpurea, Piper longum, Berberis aristata, Cassia occidental reported to have a wide range of antioxidant activity. It might postulated that the hepatoprotective effect of VLS is may be due to its inhibitory effect on free radical formation as evident by recovery of CAT, GSH and SOD contents towards normalization and decreased lipid peroxidation (MDA). Other biochemical and histopathological parameters indicate the structural and functional integrity of the hepatic cells and provide further support to the proposed mechanism of action. VLS appears to be safe and effective future therapy for treatment of liver fibrosis. However, the hepatoprotective and antioxidant properties of VLS need to be confirmed using the larger number of animals, by characterizing the active constituent(s) of these plants as well as its mechanism(s) of action.

## CONCLUSION

VLS is liquid poly herbal formulation having hepato-spleno stimulant property. In the present study, VLS rich in antioxidant compounds reduced CCl<sub>4</sub> induced hepatotoxicity by increasing antioxidant enzyme activities, inhibiting lipid peroxidation and decreasing the levels of serum hepatic marker enzymes. The restoration of hepatic enzyme activities indicated the improvement in functional status of liver and the improved excretory and secretary capacity of hepatocytes. The serum and hepatic antioxidant results of VLS have been further confirmed by the histopathological analysis of liver tissues. The results also suggest that its mechanism of action might be associated with the antioxidative activity. Our work substantiated the well known correlation between the hepatoprotective activity and antioxidant activities. Further studies are in progress to identify the active constituent responsible for the hepatoprotective and antioxidant activity of Virgoliv syrup. Thus, the results provide a basis for usefulness of VLS in the treatment of liver fibrosis.

### **CONFLICT OF INTERESTS**

We declare that we have no conflict of interest.

### REFERENCES

- Yang JY, Li Y, Wang F, Wu C. Hepatoprotective effects of apple polyphenols on CCl₄-induced acute liver damage in mice. J Agric Food Chem 2010;58:6525-31.
- Kumar SS, Kumar BR, Mohan GK. Hepatoprotective effect of *Trichosanthes cucumerina* Var cucumerina L. on carbon tetrachloride induced liver damage in rats. J Ethanopharmacol 2009;123:347-50.
- Lan Y, Wang C, Ye J, Li H. Hepatoprotective effects of polyprenols from *Ginkgo biloba* L. Leaves on CCl<sub>4</sub>-induced hepatotoxicity in rats. Fitoterapia 2011;82:834-40.
- 4. Karan M, Vasisht K, Handa SS. Antihepatotoxic activity of *Swertia chirata* on carbon tetrachloride induced hepatotoxicity in rats. Phytother Res 1999;13:24-30.
- Takate S, Pokharkar R, Chopad V. Hepatoprotective activity of the aqueous extract of *Launaea intybacea* Beauv against carbon tetrachloride induced hepatic injury in Albino rats. J Pharm Sci Tech 2010;2(7):247-51.
- Brautbar N, Williams IIJ. Industrial solvents and liver toxicity: risk assessment, risk factors and mechanisms. Int J Hyg Environ Health 2002;205:479-91.
- Brattin WJ, Glende Jr EA, Recknagel RO. Pathological mechanisms in carbon tetrachloride hepatotoxicity. J Free Radical Biol Med 1985;1:27-38.
- 8. Recknagel RO, Glende Jr EA, Dolak JA, Waller RL. Mechanisms of carbon tetrachloride toxicity. Pharmacol Ther 1989;43:139-54.
- Shen X, Tang Y, Yang R, Yu L, Fang T, Duan J. The protective effect of *Zizyphus jujube* fruit on carbon tetrachloride induced hepatic injury in mice by antioxidative activities. J Ethnopharmacol 2009;122:555-60.
- Janbaz KH, Saeed SA, Gilani AH. Protective effect of rutin on paracetamol and CCl<sub>4</sub> induced hepatotoxicity in rodents. Fitoterapia 2002;73:557-63.
- Kuriakose GC, Kurup GM. Antioxidant activity of *Aulosira fertilisima* on CCl<sub>4</sub> induced hepatotoxicity in rats. Indian J Exp Biol 2008;46:52-9.
- 12. Shetty RS, Quereshi AA, Viswanath SAH, Patil T, Prakash T, Prabhu K, *et al.* Hepatoprotective activity of *Calotropis procera* flowers against paracetamol induced hepatic injury in rats. Fitoterapia 2007;78:451-4.
- Chouhan KN, Patel MB, Valera HR, Patil SD, Suraana SJ. Hepatoprotective activity of flowers of *Cassia auriculata* R. Br. against paracetamol induced liver injury. J Nat Rem 2009;9(1):85-90.
- 14. McCay PB, Lai EK, Poyer JL, DuBose CM, Janzen EG. Oxygen-and carbon-centered free radical formation during carbon tetrachloride metabolism. Observation of lipid radicals *in vivo* and *in vitro*. J Biol Chem 1984;259:2135-43.
- 15. Edwards MJ, Keller BJ, Kauffman FC, Thurman RG. The involvement of Kupffer cells in carbon tetrachloride toxicity. Toxicol Appl Pharmacol 1993;119:275-9.
- Elsisi AE, Earnest DL, Sipes IG. Vitamin A potentiation of car-bon tetrachloride hepatotoxicity: role of liver macrophages and active oxygen species. Toxicol Appl Pharmacol 1993;119:295-301.
- Jiang W, Gao M, Sun S, Bi A, Xin Y, Han X, *et al.* Protective effect of l-theanine on carbon tetrachloride-induced acute liver injury in mice. Biochem Biophys Res Commun 2012;422:344-50.
- Subramoniam A, Evans DA, Rajasakhran SP. Hepatoprotective activity of *Trichopuszeyl anicus* extracts against paracetamol induced damage in rats. Indian J Exp Biol 1998;36:385-9.
- Gurpreet K, Zoobi J, Mohammed A, Sarwar MA. Punica granatum (pomegranate) flower extract possesses potent antioxidant activity and abrogates Fe-NTA induced hepatotoxicity in mice. Food Chem Toxicol 2006;44:984-93.
- Zeashan H, Amresha G, Singh S, Rao CV. Hepatoprotective and antioxidant activity of *Amaranthus spinosus* against CCl<sub>4</sub> induced toxicity. J Ethnopharmacol 2009;125:364-6.
- Yang JY, Li Y, Wang F, Wu C. Hepatoprotective effects of apple polyphenols on CCl4-induced acute liver damage in mice. J Agric Food Chem 2010;58:6525-31.
- 22. Lin X, Liu X, Huang Q, Zhang S, Zheng L, Wei L, *et al.* Hepatoprotective effects of the polysaccharide isolated from

*Tarphochlamys affinis* (Acanthaceae) against CCl<sub>4</sub>-induced hepatic injury. Biol Pharm Bull 2012;35:1574-80.

- 23. OECD Guideline for The Testing of Chemicals: Guidance document on acute oral toxicity, Environmental health and safety monograph series on testing and assessment; 2000.
- 24. Ohkawa H, Ohishi N, Yagi K. Assay for lipid peroxides in animal tissues by thiobarbituric acid reaction. Ann Biochem 1979;95:351-8.
- Beutler E, Duron O, Kelly B. Improved method for the determination of blood glutathione. J Lab Clin Med 1963;61:882-90.
- Chance B, Mackley A. Assays of catalases and peroxides. Methods Enzymol 1955;2:764-75.
- Dechaatelet LR, McCall CE, McPhail LC, Johnston Jr RB. Superoxide dismutase activity in leukocytes. J Clin Invest 1974;53:1197-201.
- Kodai S, Takemura S, Minamiyama Y, Hai S, Yamamoto S, Kubo S, *et al.* Sallyl cysteine prevents CCl<sub>4</sub>-induced acute liver injury in rats. Free Radic Res 2007;41:489-97.
- 29. Tien YC, Liao JC, Chiu CS, Huang TH, Yang CH, Chang WT, *et al.* Esculetin ameliorates carbon tetrachloride-mediated hepatic apoptosis in rats. Int J Mol Sci 2011;12:4053-67.
- 30. Kim HY, Park J, Lee KH, Lee DU, Kwak JH, Kim YS, *et al.* Ferulic acid protects against carbon tetrachloride-induced liver injury in mice. Toxicol 2011;6:104-11.
- Weber LW, Boll M, Stampfl A. Hepatotoxicity and mechanism of action of haloalkanes: carbon tetrachloride as a toxicological model. Crit Rev Toxicol 2003;33:105-36.
- Ishwer K, Mohd AK, Yusufuddin I, Veerana GA. Hepatoprotective potential of ethanolic and aqueous extract of flowers of *Sesbania grandiflora* (Linn) induced by CCl<sub>4</sub>. Asian Pac J Trop Biomed 2012:2(2):S670-S9.
- Dang SS, Wang BF, Cheng YA, Song P, Liu ZG, Li ZF. Inhibitory effects of saikosaponin-d on CCl<sub>4</sub> induced hepatic fibrogenesis in rats. World J Gastroenterol 2007;13:557-63.
- Lin HM, Tseng HC, Wang CJ, Lin JJ, Lo CW, Chou FP. Hepatoprotective effects of *Solanum nigrum* Linn extract against CCl<sub>4</sub> induced oxidative damage in rats. Chem Biol Interact 2008;171:283-93.

- Kamm JJ, Dashman T, Conney AH, Burns JJ. Protective effect of ascorbic acid on hepatotoxicity caused by sodium nitrite plus aminopyrine. Proc Natl Acad Sci USA 1973;70:747-9.
- Naziroğlu M, Cay M, Ustündağ B, Aksakal M, Yekeler H. Protective effects of vitamin E on carbon tetrachloride-induced liver damage in rats. Cell Biochem Funct 1999;17:253-9.
- Ozturk IC, Ozturk F, Gul M, Ates B, Cetin A. Protective effects of ascorbic acid on hepatotoxicity and oxidative stress caused by carbon tetrachloride in the liver of Wistar rats. Cell Biochem Funct 2009;27:309-15.
- Vitaglione P, Morisco F, Caporaso N, Fogliano V. Dietary antioxidant compounds and liver health. Crit Rev Food Sci Nutr 2004;44:575-86.
- 39. Wang BJ, Liu CT, Tseng CY, Wu CP, Yu ZR. Hepatoprotective and antioxidant effects of Bupleurum kaoi Liu (Chao et Chuang) extract and its fractions fractionated using supercritical CO2 on CCl<sub>4</sub>induced liver damage. Food Chem Toxicol 2004;42:609-17.
- Timmerman KP. Molecular characterization of corn glutathione-Stransferase isozymes involved in herbicide detoxification. Physiol Plant 1989;77:465-71.
- 41. Reiter RJ, Tan D, Osuna C, Gitto E. Actions of melatonin in the reduction of oxidative stress. J Biomed Sci 2000;7:444-58.
- 42. Blake DR, Allen RE, Lunee J. Free radicals in biological systems: a review oriented to the inflammatory process. Br Med Bull 1987;43:371-85.
- Jayakumar T, Ramesh E, Geraldine P. Antioxidant activity of the oyster mushroom, *Pleurotus ostreatus* on CCl<sub>4</sub> induced liver injury in rats. Food Chem Toxicol 2006;44:1989-96.
- 44. Cantin AM, White TB, Cross CE, Forman HJ, Sokol RJ, Borowitz D. Antioxidants in cystic fibrosis conclusions from the CF Antioxidant Workshop, Bethesda, MD, November 11–12, 2003. Free Radical Biol Med 2007;42:15-31.
- Boll M, Weber LW, Becker E, Stampfl A. Mechanism of carbon tetrachloride-induced hepatotoxicity. Hepatocellular damage by reactive carbon tetrachloride metabolites. Z Naturforsch C 2001;56:649-59.
- 46. Burton GW, Ingold KU. Vitamin E as an *in vitro* and *in vivo* antioxidant. Ann NY Acad Sci 1989;570:7-22.
- Karp SJ. Clinical implications of advances in the basic science of liver repair and regeneration. Am J Transplan 2009;9:1973-80.